

* Average about Bones :- Total 206

- Long bones → (90)
- Short bones → (28)
- Flat bones → (36)
- Sesamoid bones → (4)
- Irregular bones → (48)

(1) Long bones (90)

Upper Extremity	Lower Extremity
• Humerus - 2	• Femur - 2
• Radius - 2	• Tibia - 2
• Ulna - 2	• Fibula - 2
• Metacarpals - 10	• Metatarsals - 10
• Phalanges - 28	• Phalanges - 28
• Clavicle - 2	

(2) Short bones (28)

Carpals/Wrist Tarsals/Ankle

- Scaphoid - 2
- Lunate - 2
- Triquetrum - 2
- Hamate - 2
- Capitate - 2
- Trapezoid - 2
- Trapezium - 2
- Talus - 2
- Navicular - 2
- Cuboid - 2
- Calcaneus - 2
- Medial Cuneiform - 2
- Intermediate Cuneiform - 2
- Lateral Cuneiform - 2

(4) Sesamoid Bones (4)

→ Pisiform (2)

→ Patella (2)

(3) Irregular Bones (48)

→ Hip Bones (2)

→ Vertebral Column:

② Cervical - 7

③ Thoracic - 12

④ Lumbar - 5

⑤ Sacrum - 1

inferior Nasal Concha - 2

Palatine - 2

(3) Flat Bones (36)

- Sternum (1)
- Ribs (24)
- Skull:
 - 1) Frontal (1)
 - 2) Parietal (2)
 - 3) Occipital (1)
 - 4) Nasal (2)
 - 5) Lacrimal (2)
 - 6) Vomer (1)

} facial Bone

(6) Coccyx - 1

(1) Hyoid Bone - 1

Skull Temporal Bone - 2

Ethmoid - 1

Sphenoid - 1

Zygomatic - 2

maxilla - 2

Mandible - 1

Ear Ossicles

malleus - 2

Incus - 2

Stapes - 2

Vertebral formulae of man $C_7 T_{12} L_5 S_{(5)} C_{(4)} = 33$

Human skeleton – 206 bones

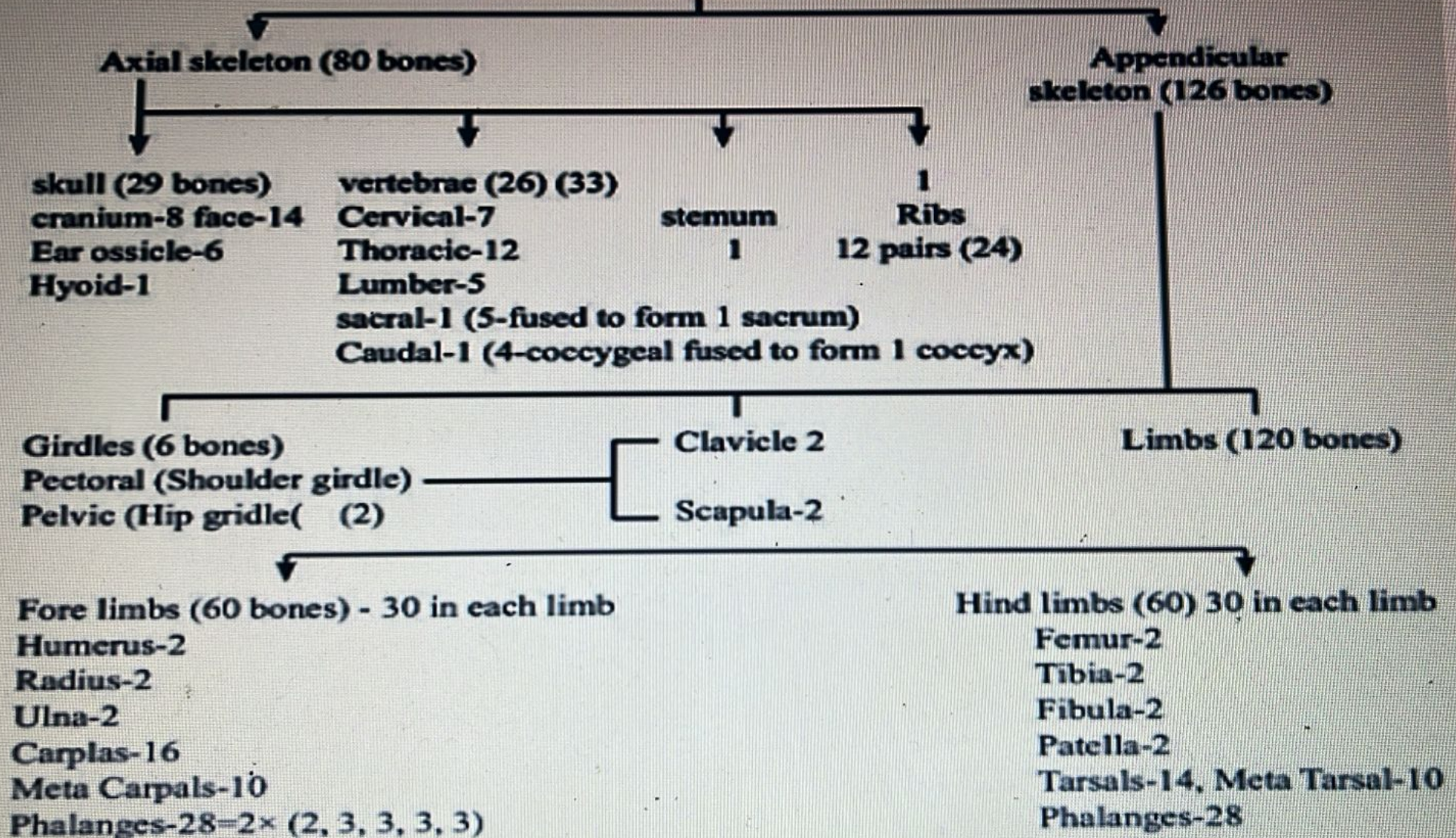

AXIAL VS APPENDICULAR

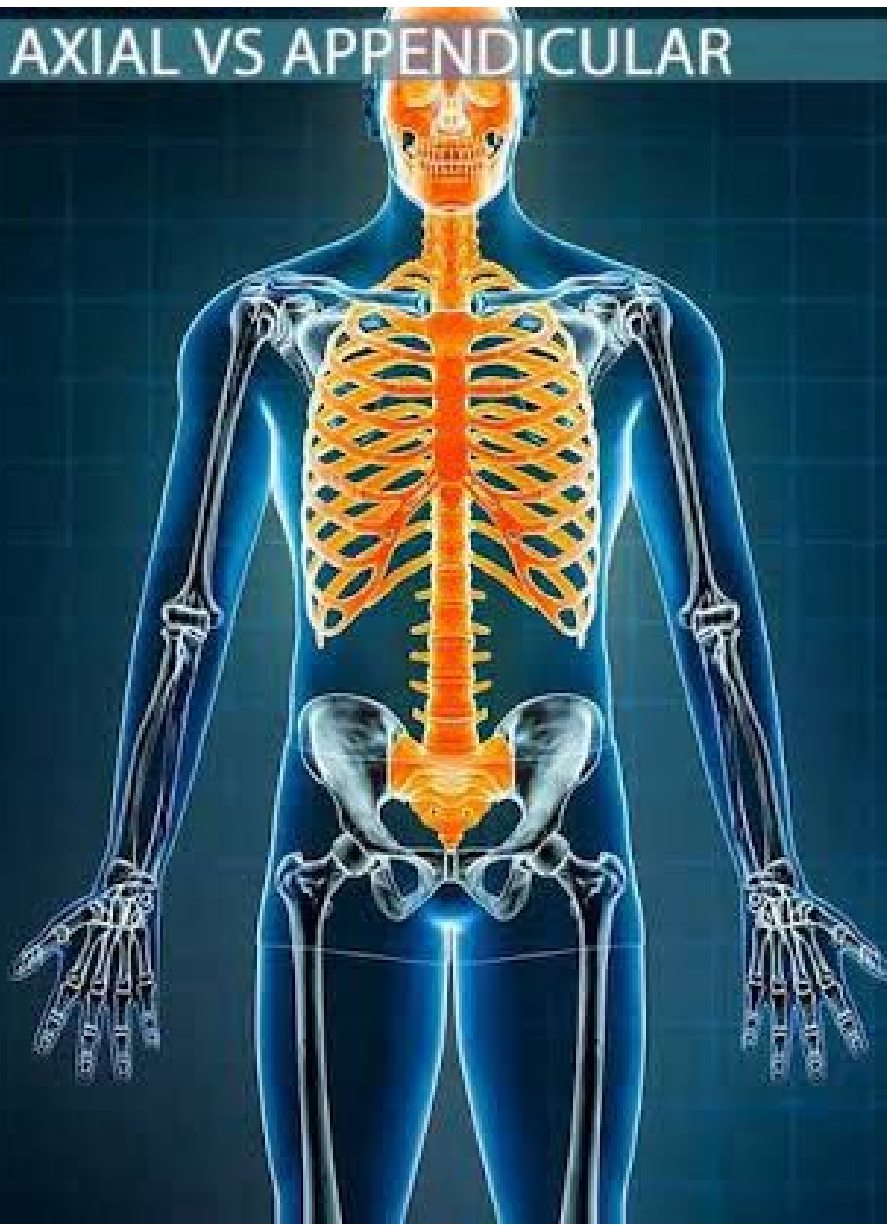

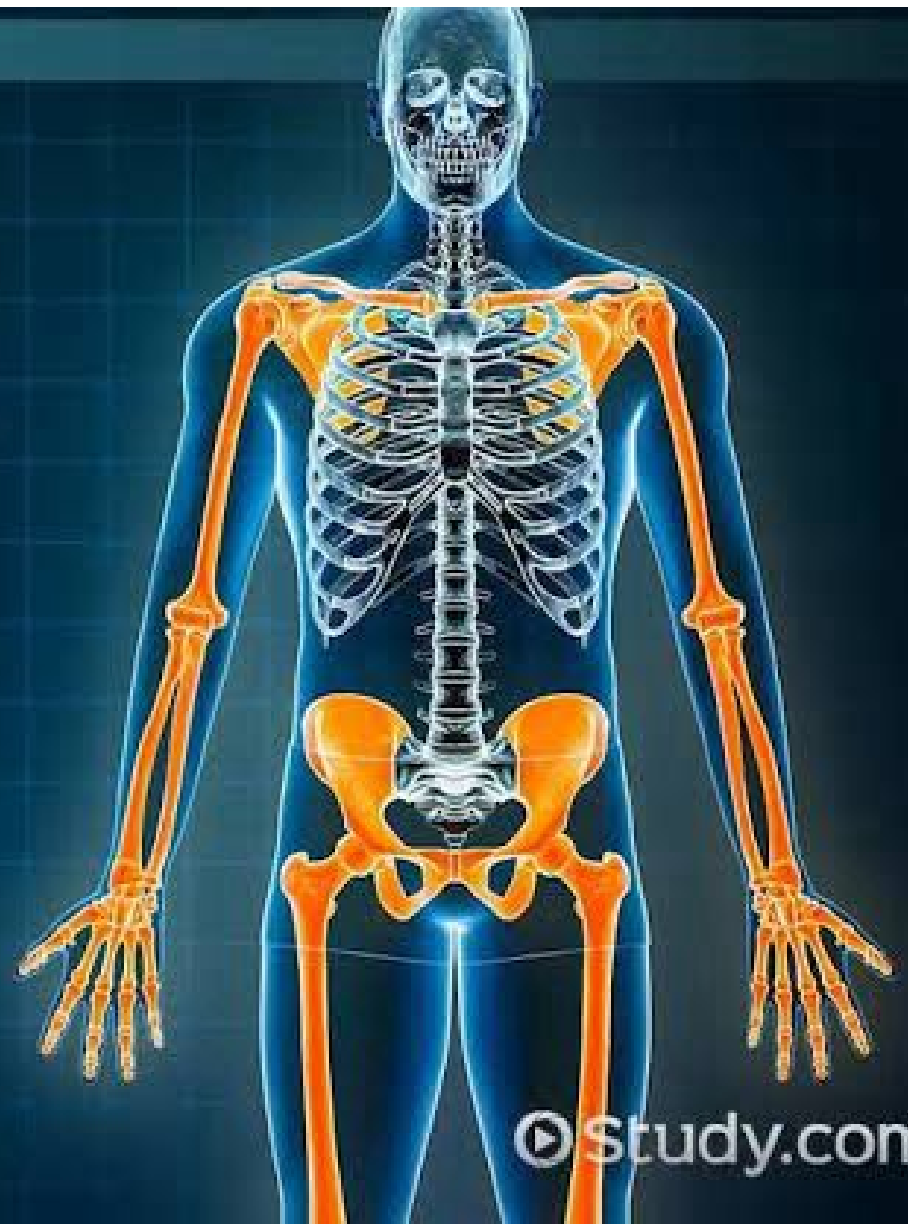

Tarsal Bones



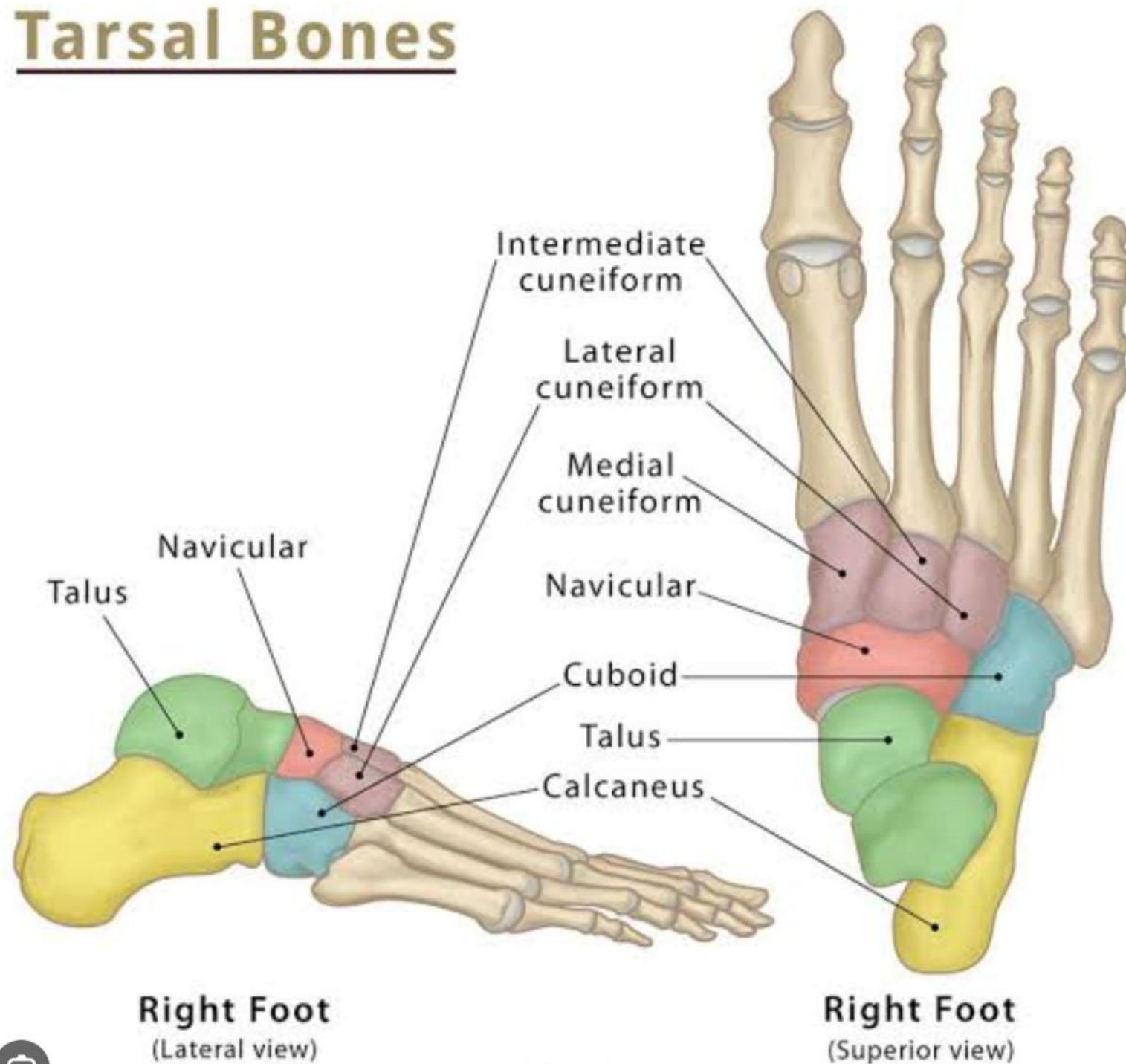

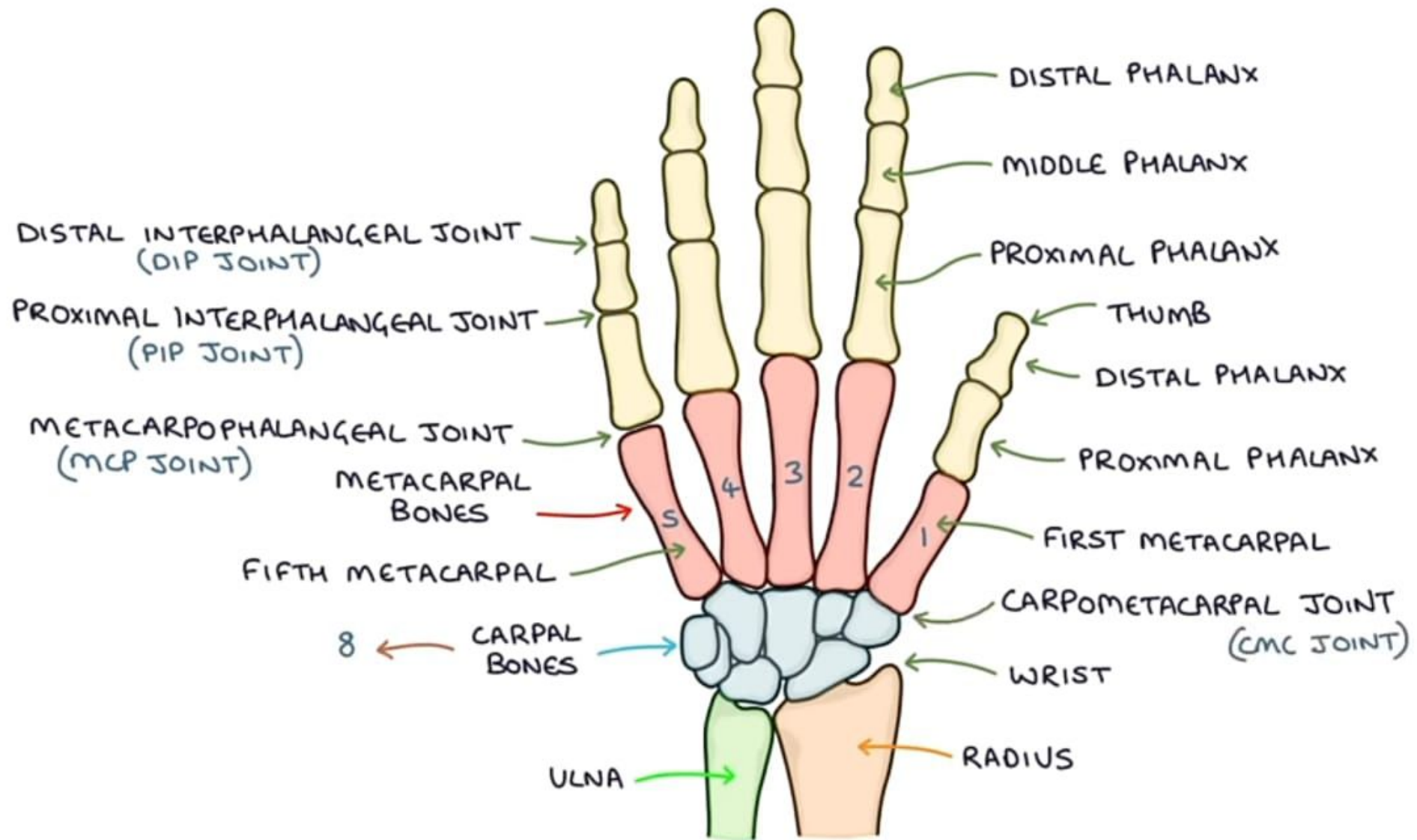

Hip Bones





 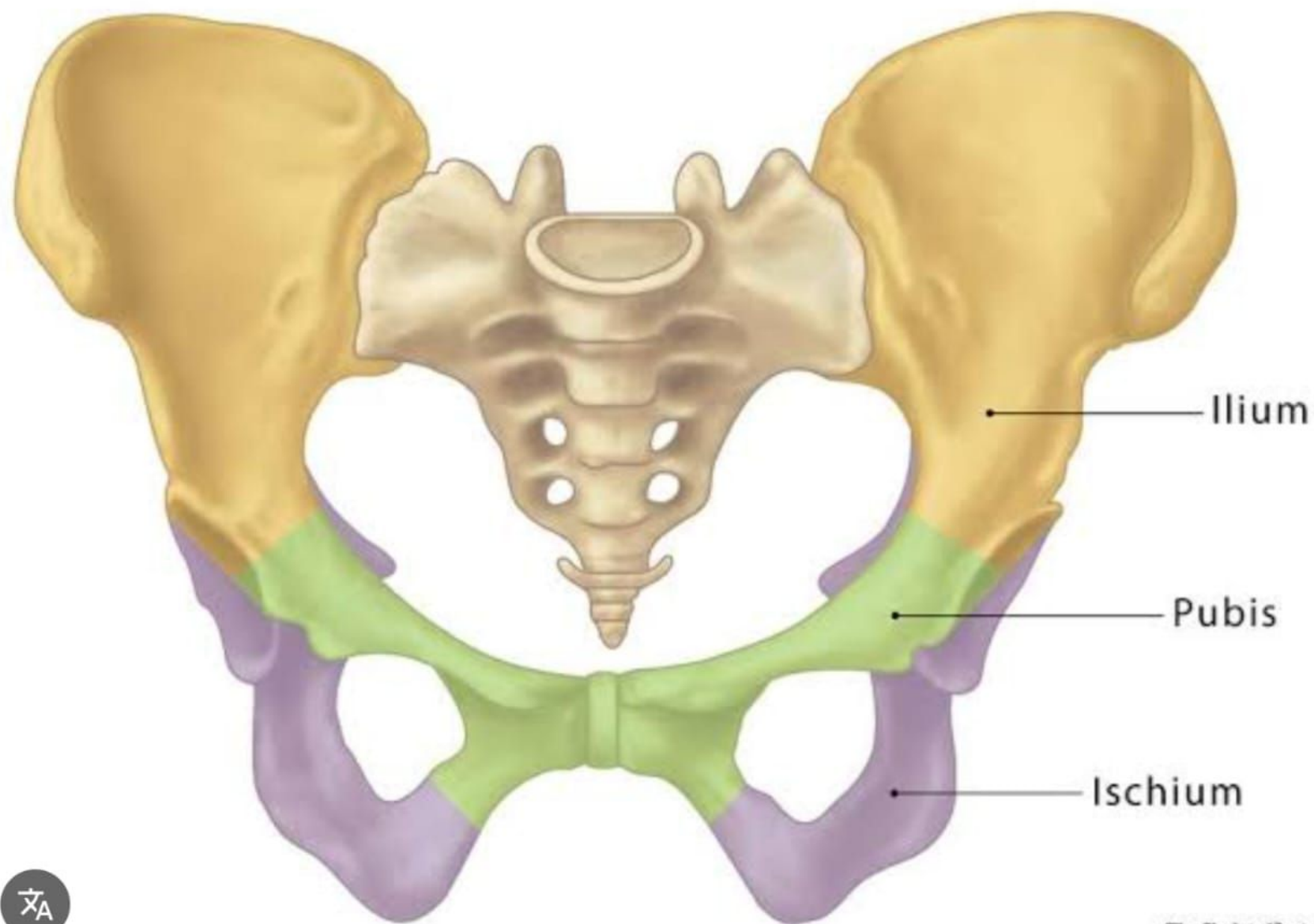  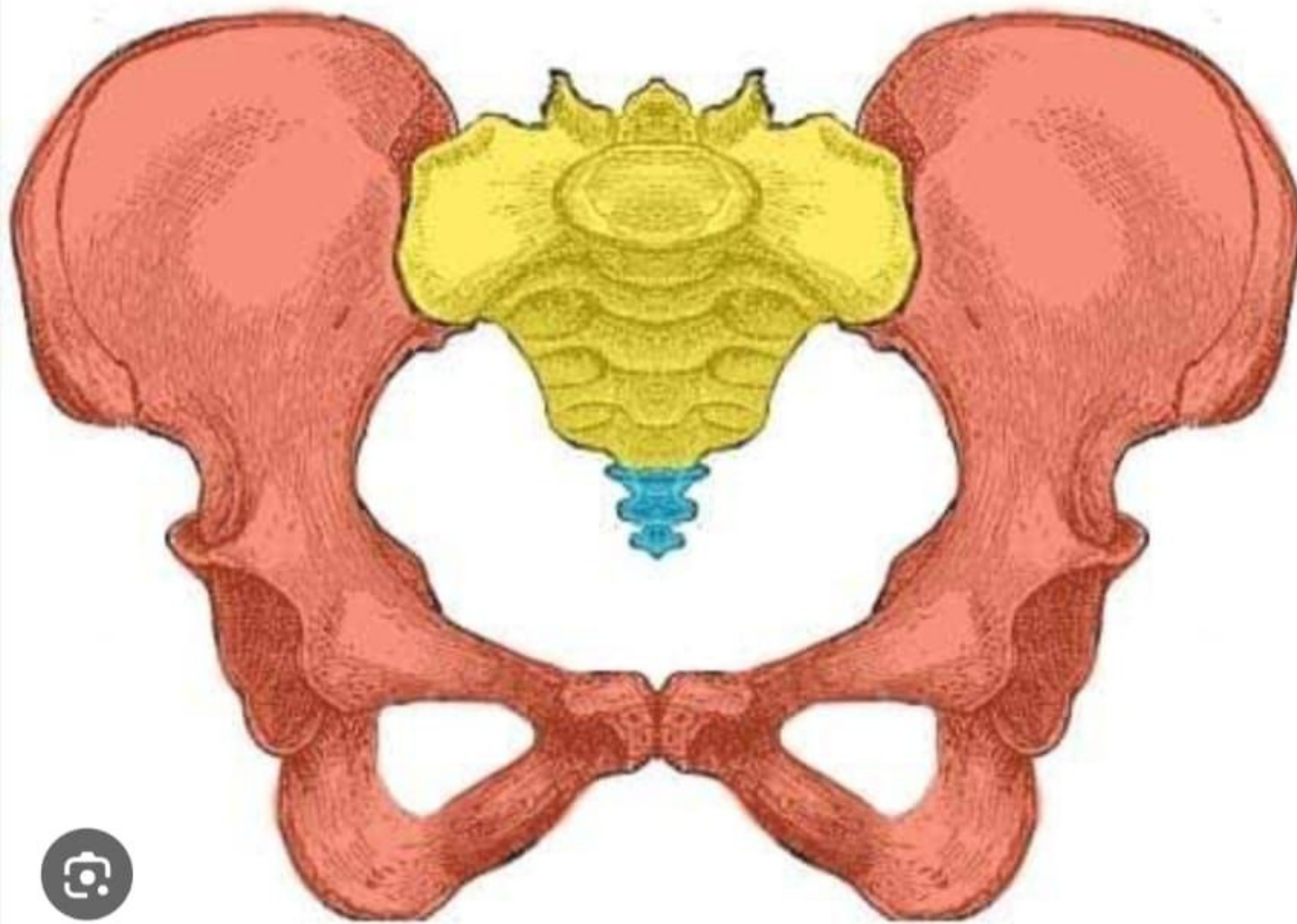  Hip bones

  Sacrum

  Coccyx



Heading

Appendicular

Girdle (6)

limbs
(120)

pectoral

pelvic

→ clavicle

→ scapula

→ A
→ C
→ e
→ tabulum

fore
limb

hind
limb

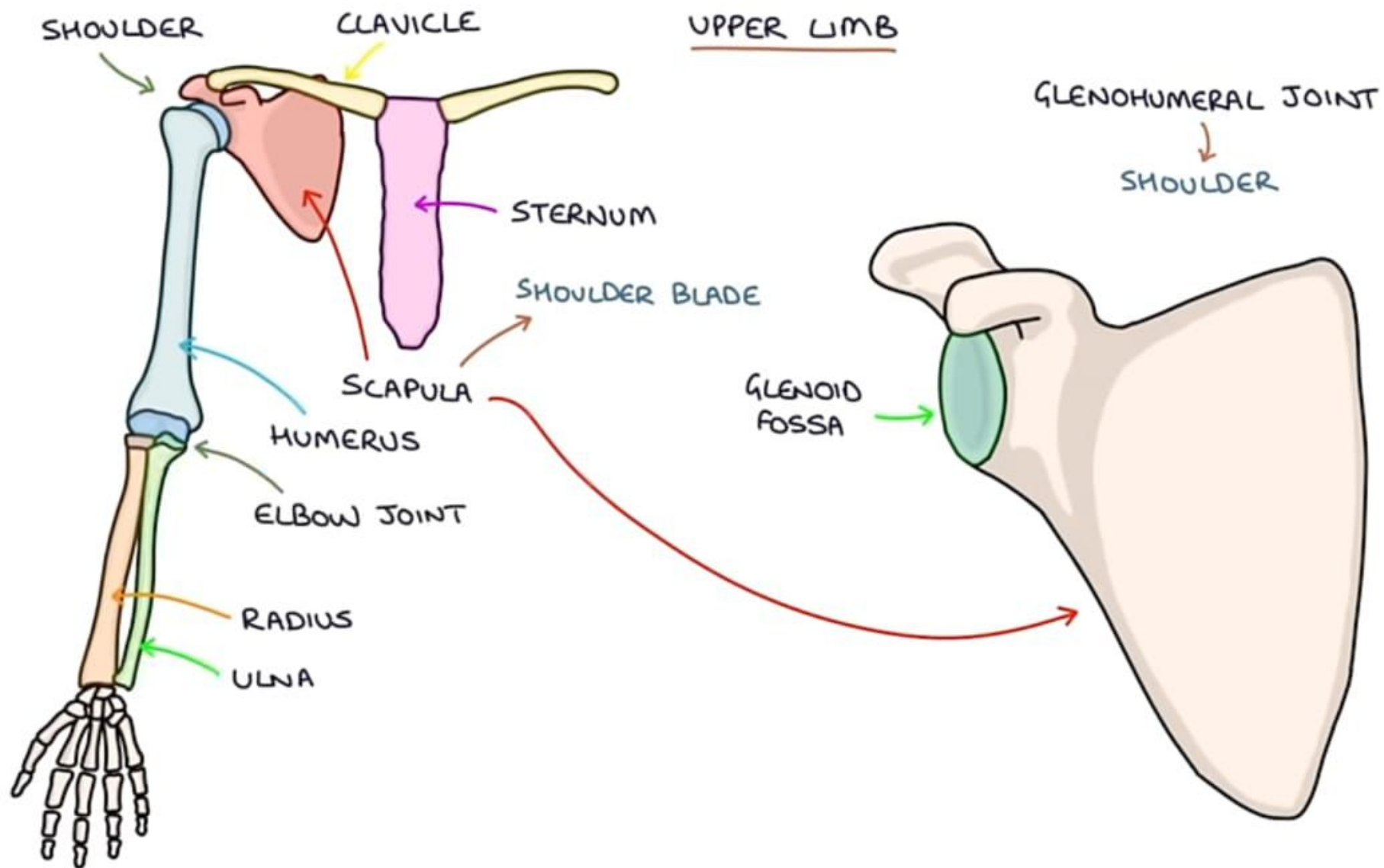

ANKLE AND FOOT



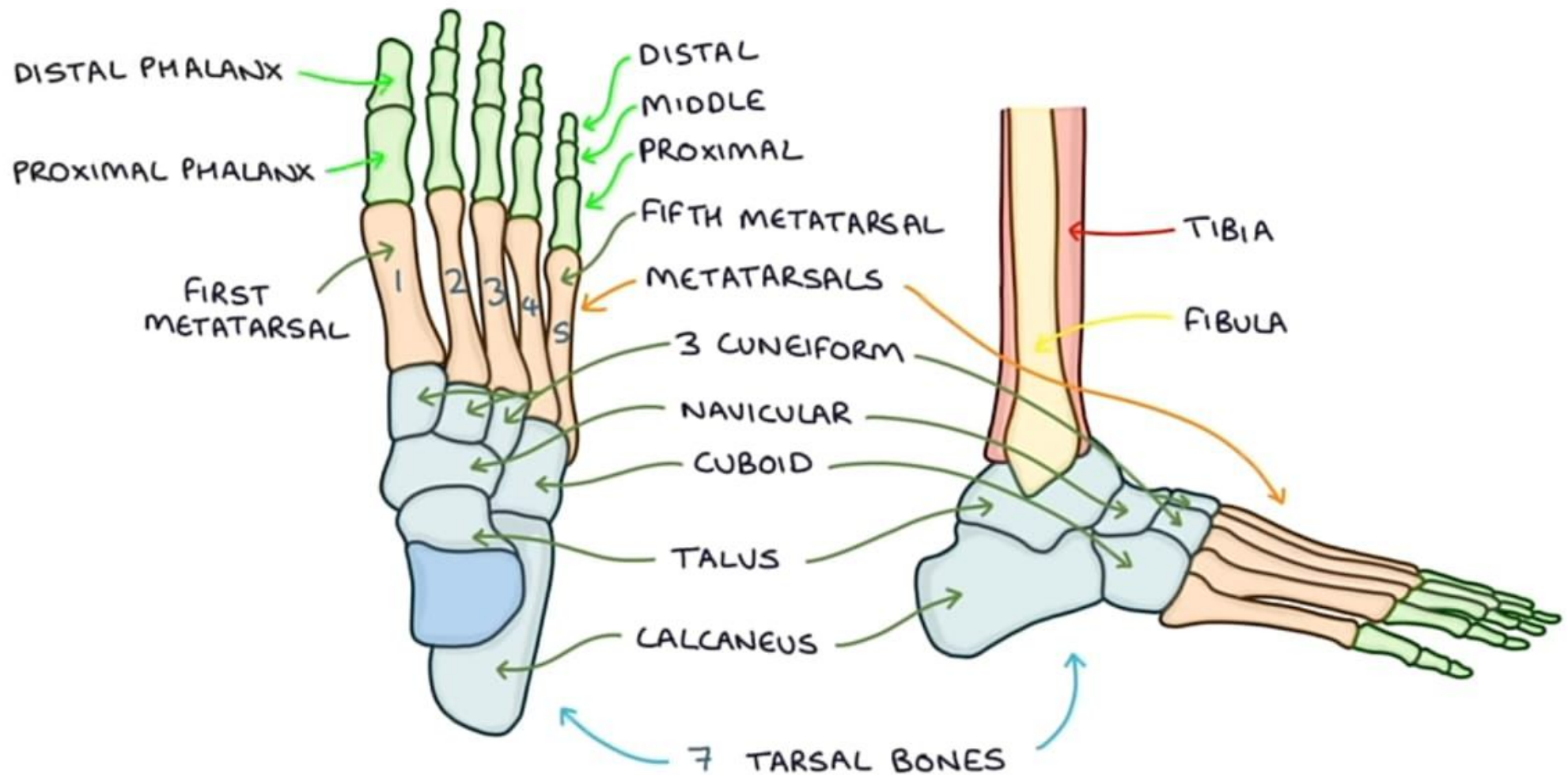

THORAX

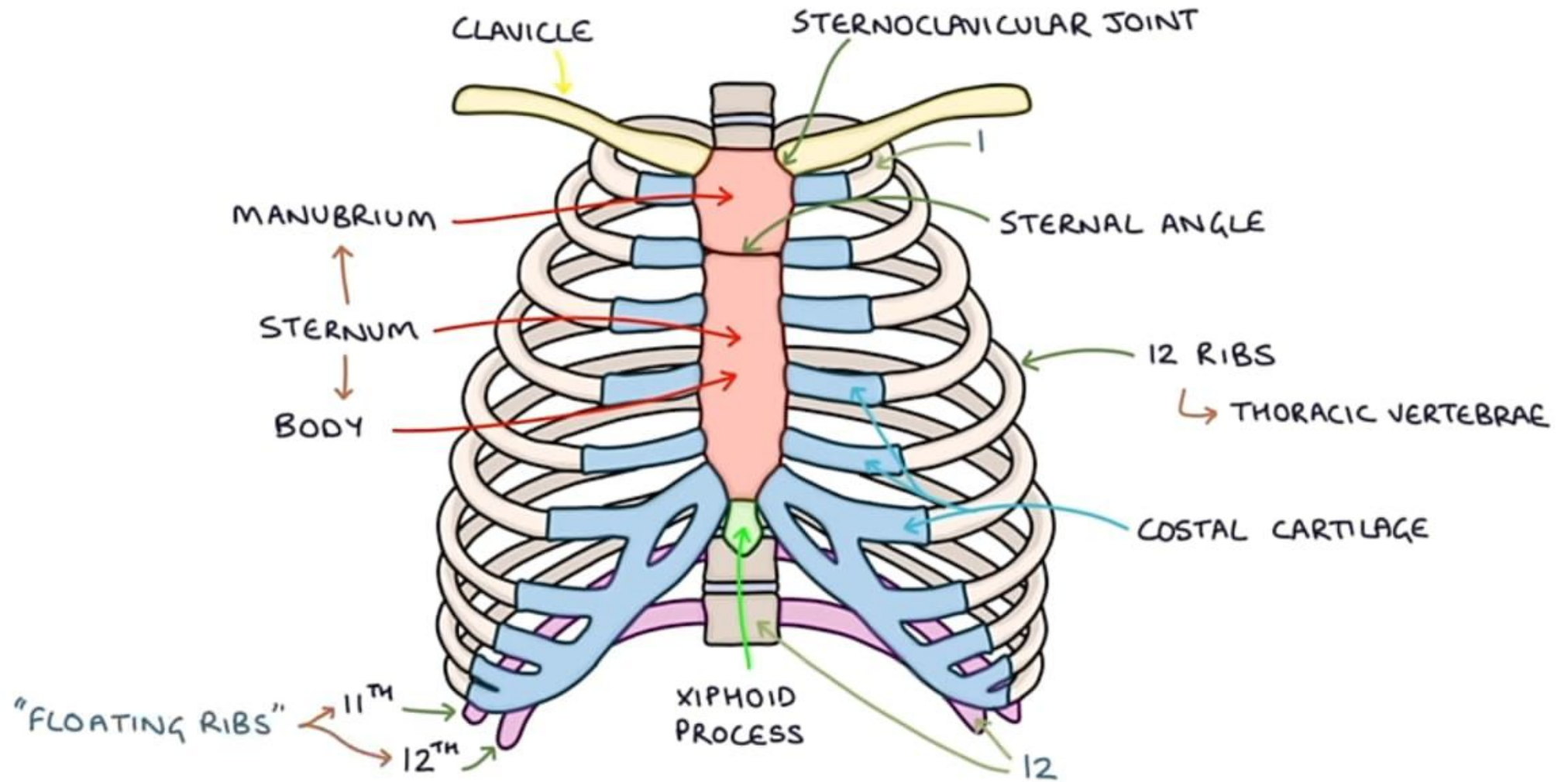

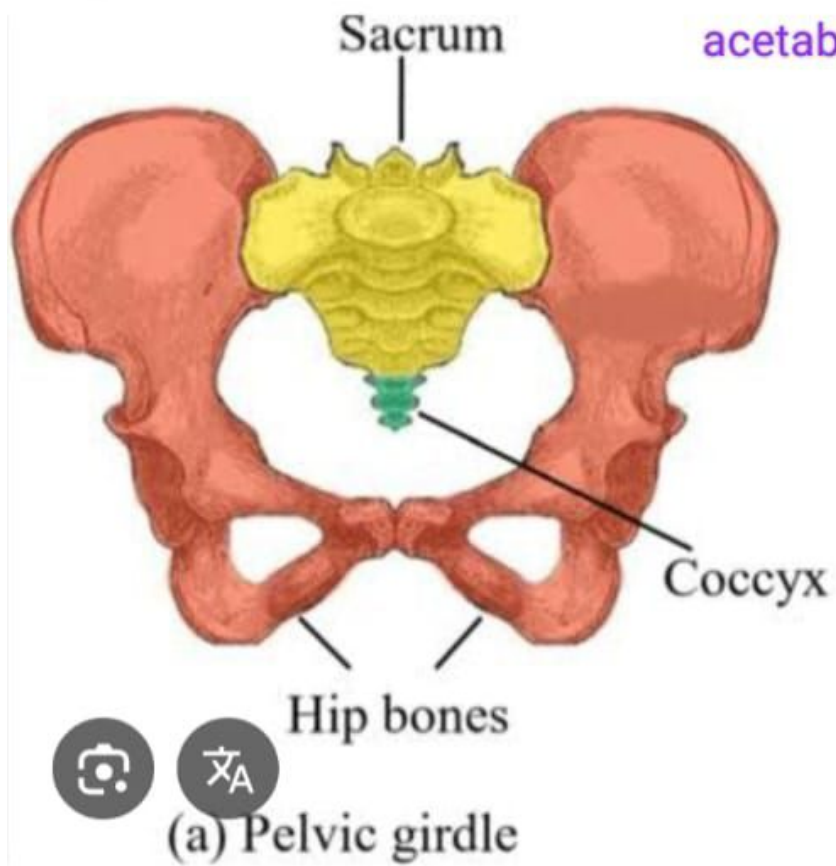

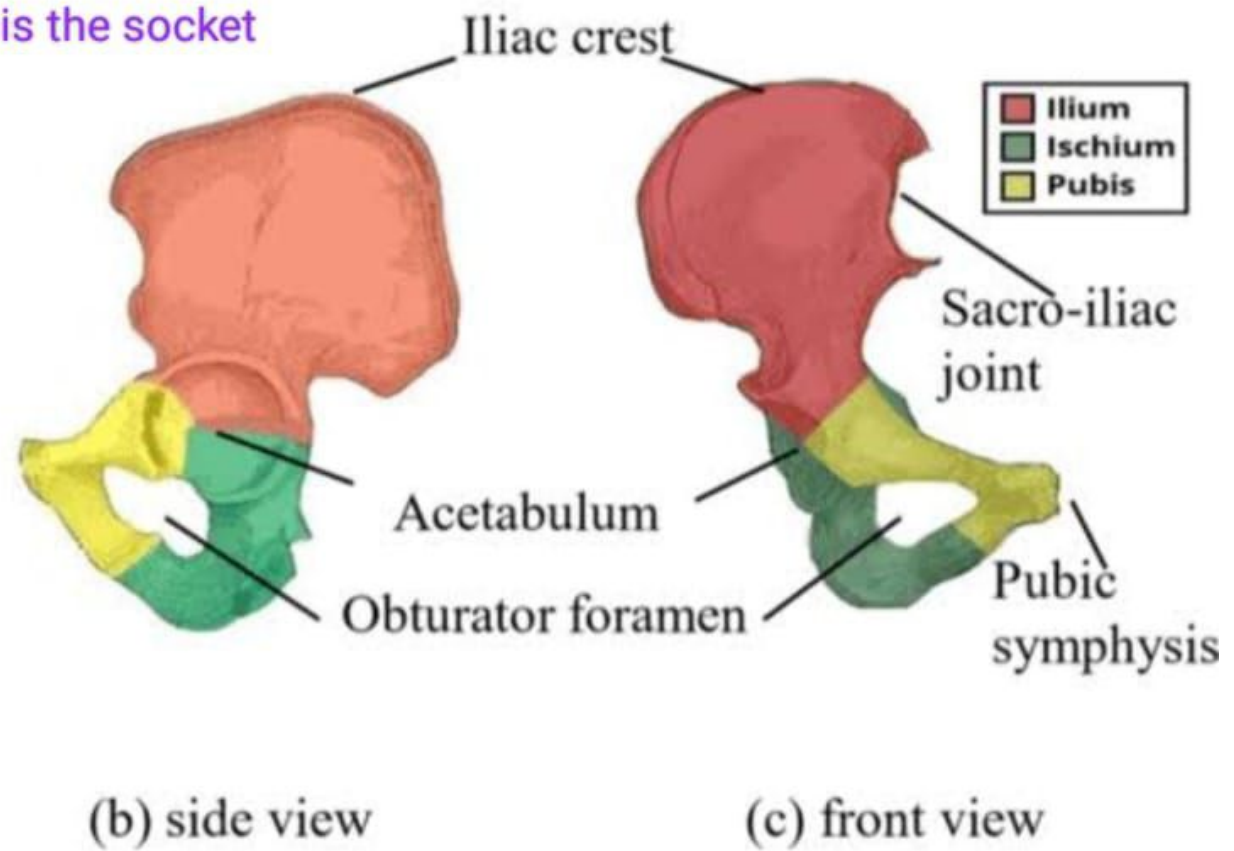

she. looks. too. pretty. try. to. catch. her
medical to lateral

Carpal Bones

- | | |
|------------|-----------|
| Scaphoid | Trapezium |
| Lunate | Trapezoid |
| Triquetrum | Capitate |
| Pisiform | Hamate |

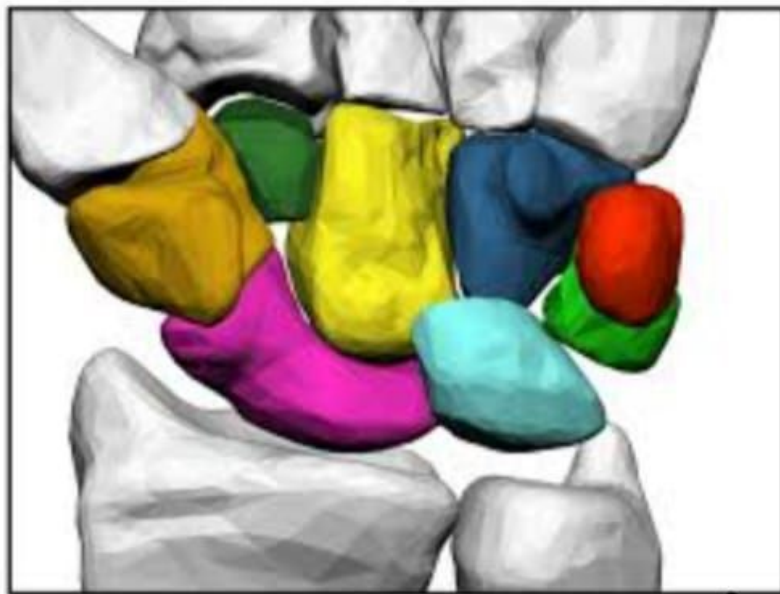

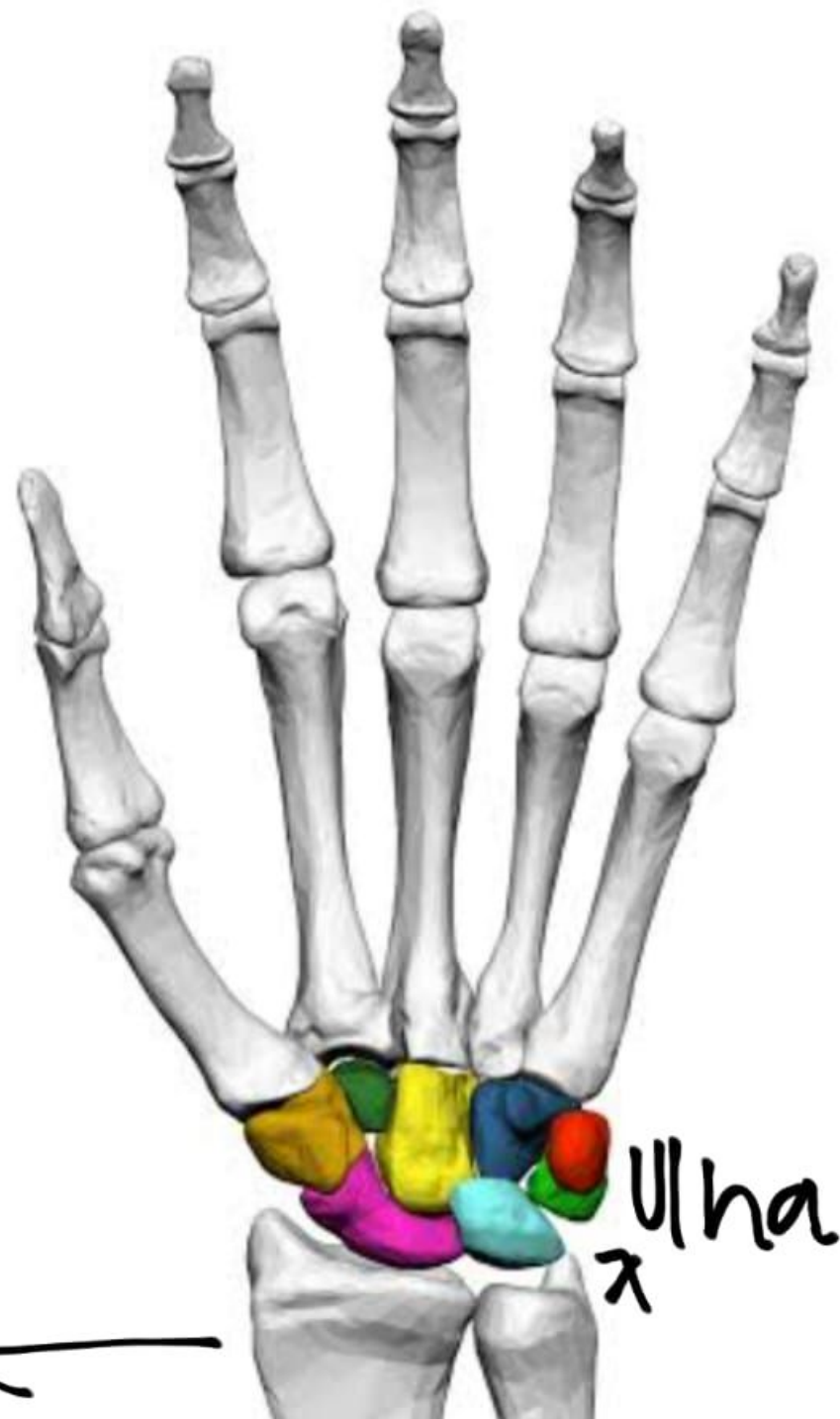

Radius ←

Ulna ↗

LOWER LIMB

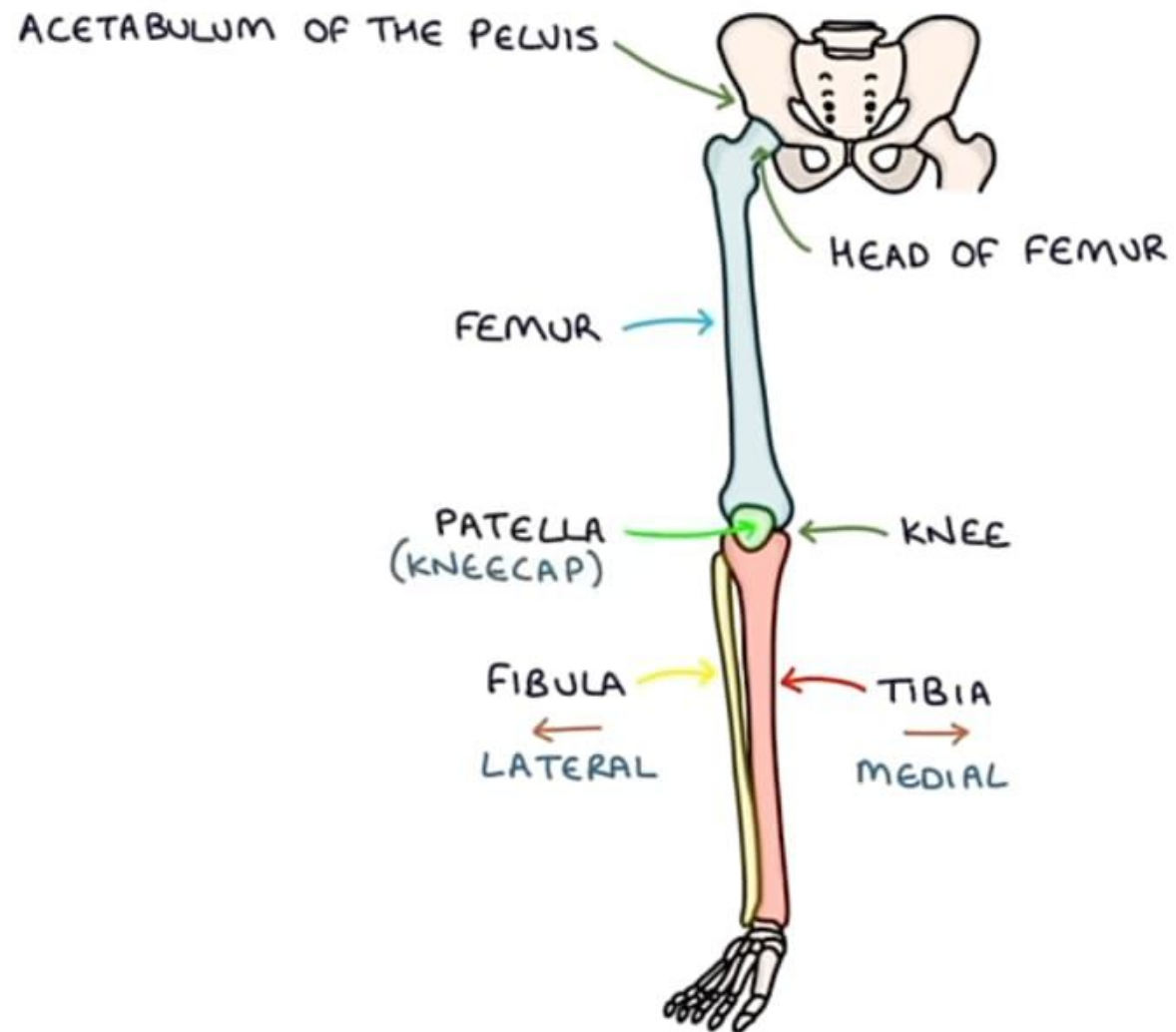

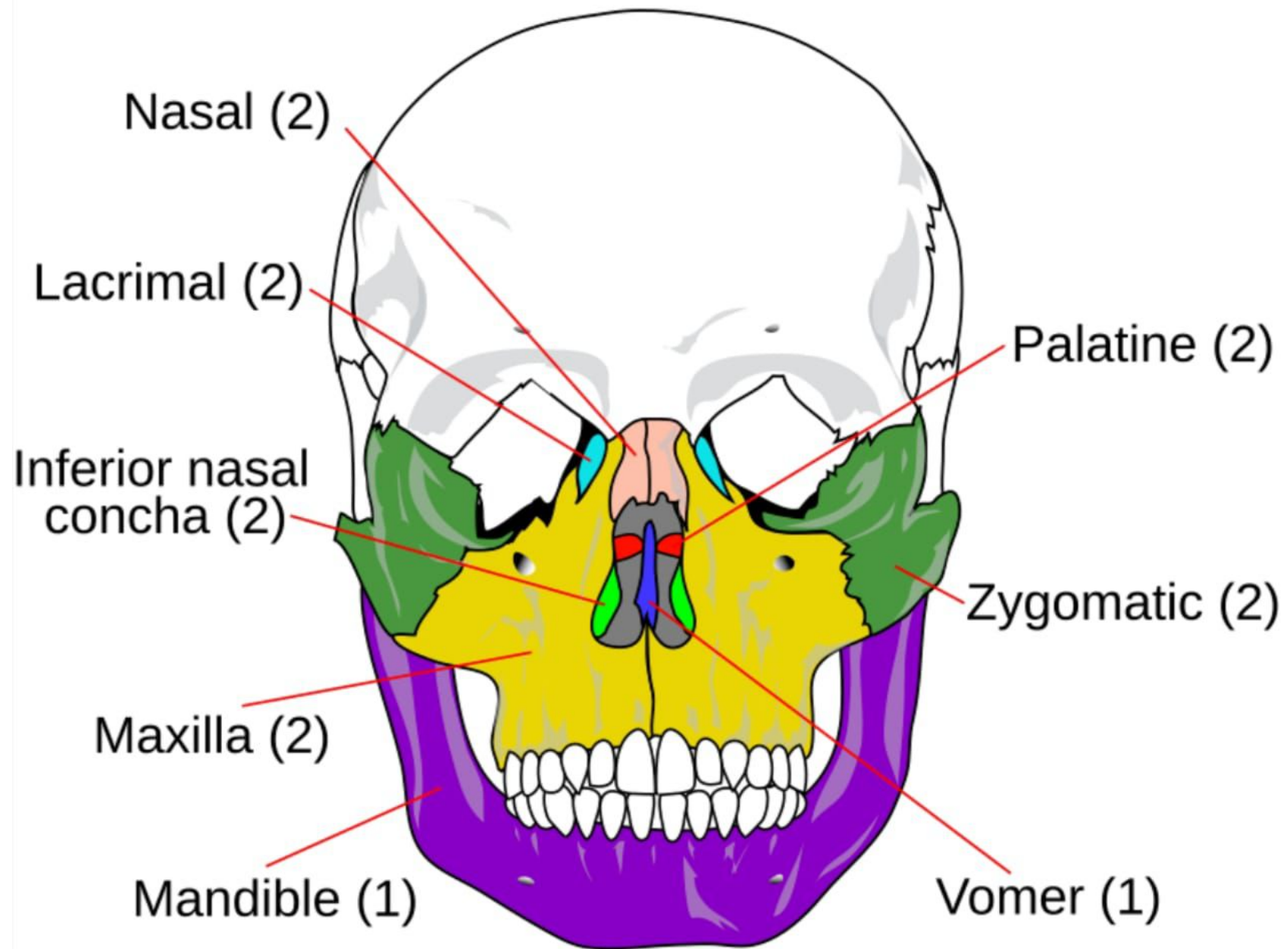

14 facial bones



vertebral column



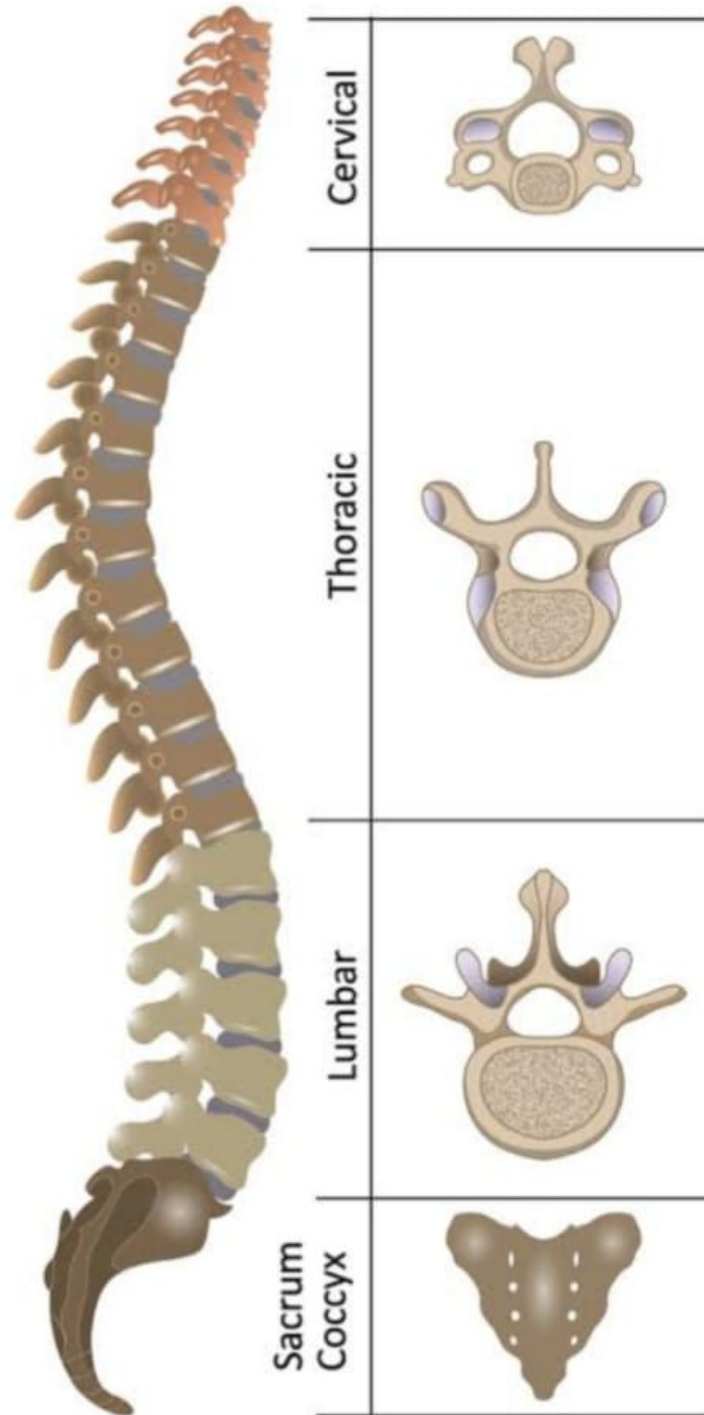

chota baby h
usko nariyal
ki choti dalte
phir sing
niklegi phir
taj pehne ga

